ELUKA RAJU 26/05/2021 10:05:11

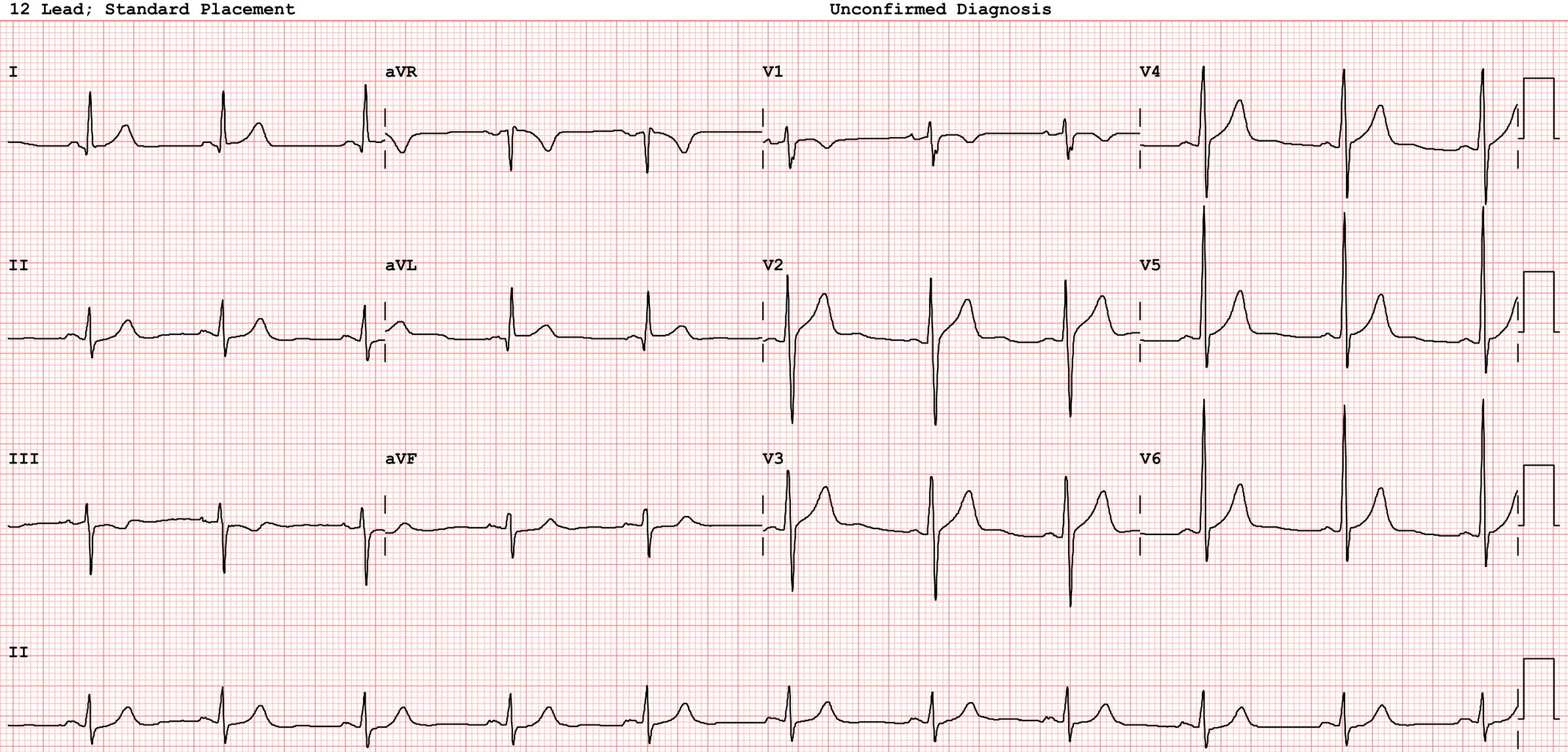
32 Years Male SRINIVASA HEART CENTRE,HNK,WGL.

Rate	65	. SINUS RHYTHM.....normal P axis, V-rate 50- 99
RR	923	. LATERAL INFARCT, ACUTE (LAD).....ST >.10mV, V5 V6 I aVL
PR	130	. BORDERLINE ST ELEVATION, ANTERIOR LEADS.....ST >0.15mV in V1-V4
QRSD	89	
QT	384	
QTcB	400	
QTcF	394	
--AXIS--		
P	26	
QRS	-10	
T	17	

- ABNORMAL ECG -

>>> Acute MI <<<

12 Lead; Standard Placement Unconfirmed Diagnosis



Device: Speed: 25 mm/sec Limb: 10 mm/mV Chest: 10.0 mm/mV F 60~ 0.15-150 Hz 100B CL P?